



PHOTOGRAPHIC EVIDENCE "A"

Address: 36 Giraffe Street, Eastridge, Mitchells Plain, Cape Town

Owner: Ayabonga Mashexa

Date photos taken: 06 January 2022

Photos taken by: Insp. Carina Bodenstein

Photos taken with: Samsung Galaxy A32 Cell Phone

Picture 1: "20220106_162748"

The dog, with wire wrapped around his hind legs, being offloaded at the SPCA Hospital by Sindiwe.





PHOTOGRAPHIC EVIDENCE "A"

Address: 36 Giraffe Street, Eastridge, Mitchells Plain, Cape Town

Owner: Ayabonga Mashexa

Date photos taken: 06 January 2022

Photos taken by: Insp. Carina Bodenstein

Photos taken with: Samsung Galaxy A32 Cell Phone

Picture 2: "20220106_162752"

Close-up of the dog in the transporting-vehicle being offloaded at the SPCA Hospital. The wire is visible being tied around both hind legs just above the hocks.





PHOTOGRAPHIC EVIDENCE "A"

Address: 36 Giraffe Street, Eastridge, Mitchells Plain, Cape Town

Owner: Ayabonga Mashexa

Date photos taken: 06 January 2022

Photos taken by: Insp. Carina Bodenstein

Photos taken with: Samsung Galaxy A32 Cell Phone

Picture 3: "20220106_162845"

Sindiwe loading the dog onto the admission-trolley, at the SPCA Hospital.





PHOTOGRAPHIC EVIDENCE "A"

Address: 36 Giraffe Street, Eastridge, Mitchells Plain, Cape Town

Owner: Ayabonga Mashexa

Date photos taken: 06 January 2022

Photos taken by: Insp. Carina Bodenstein

Photos taken with: Samsung Galaxy A32 Cell Phone

Picture 4: "20220106_162908"

Close-up side-view of the dog's hind legs being tied up with wire just above the hocks, at the SPCA Hospital.





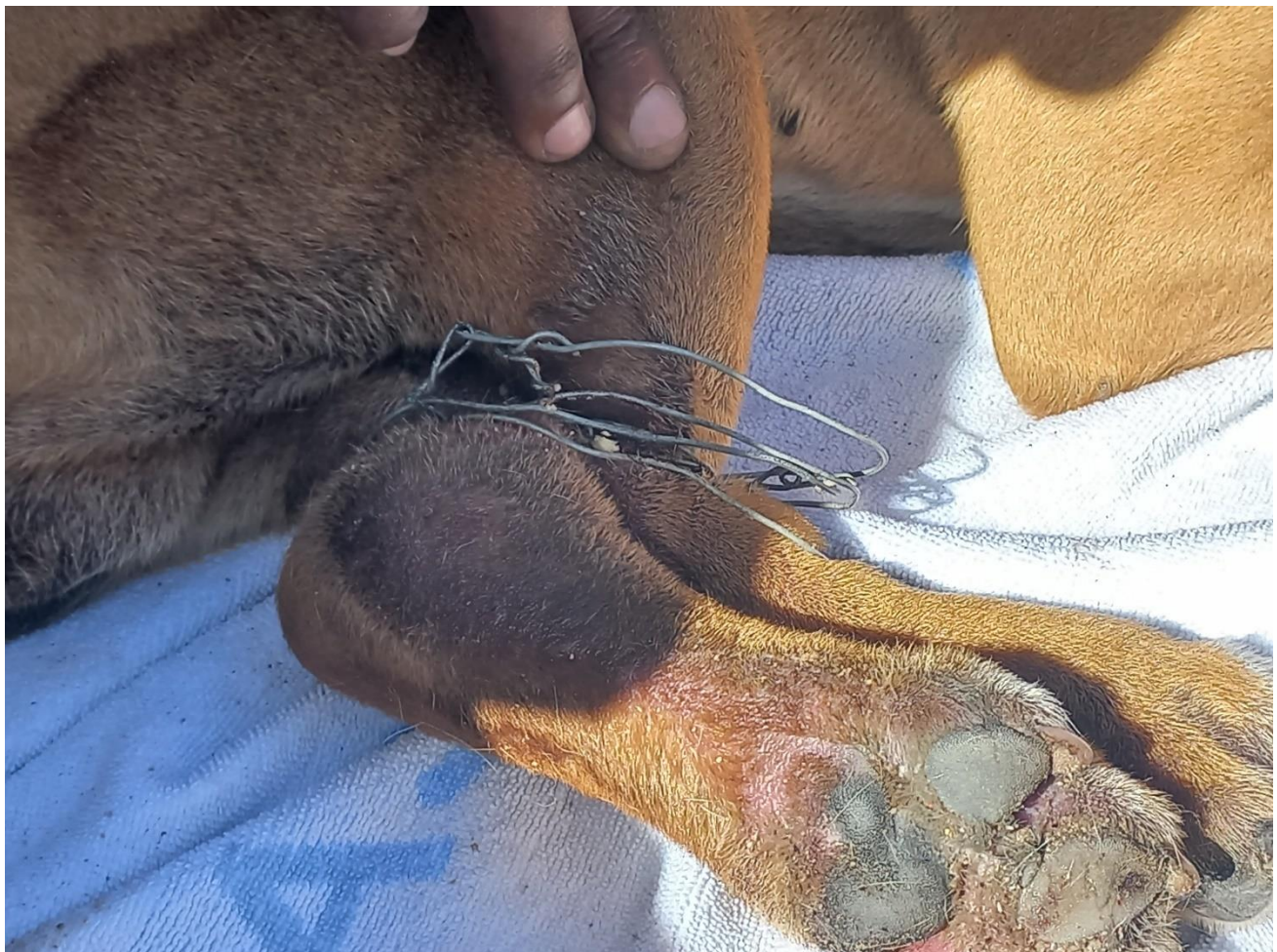

PHOTOGRAPHIC EVIDENCE "A"

Address: 36 Giraffe Street, Eastridge, Mitchells Plain, Cape Town

Owner: Ayabonga Mashexa

Date photos taken: 06 January 2022

Photos taken by: Insp. Carina Bodenstein

Photos taken with: Samsung Galaxy A32 Cell Phone

Picture 5: "20220106_164836"

Back-view of the dog's hind legs being tied up with wire just above the hocks. The wire intrusion into the flesh is clearly visible on the right leg, at the SPCA Hospital.





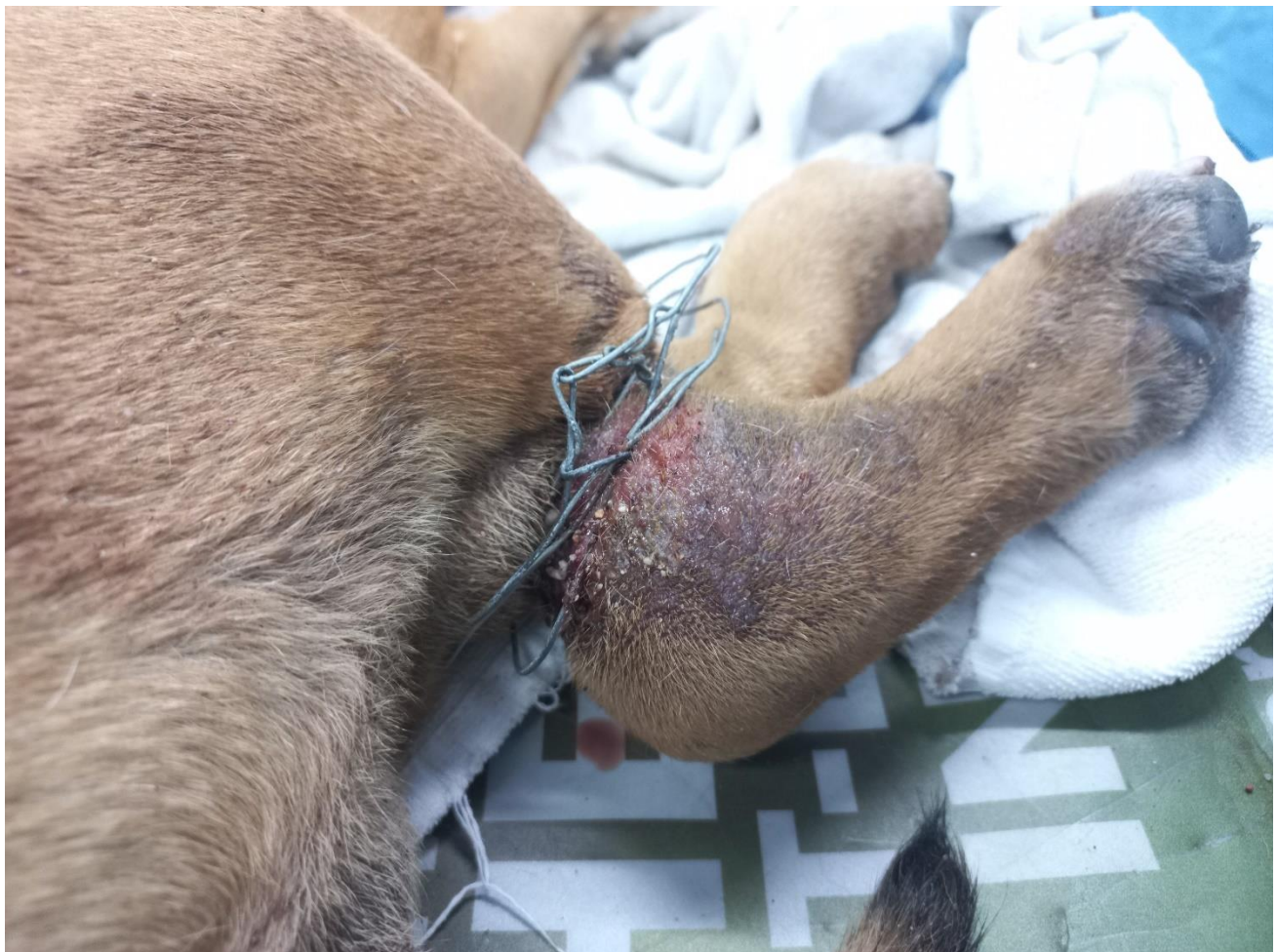

PHOTOGRAPHIC EVIDENCE "A"

Address: 36 Giraffe Street, Eastridge, Mitchells Plain, Cape Town

Owner: Ayabonga Mashexa

Date photos taken: 06 January 2022

Photos taken by: Insp. Carina Bodenstein

Photos taken with: Samsung Galaxy A32 Cell Phone

Picture 6: "20220106_164921"

Close-up front-view of both legs being tied up with wire that has intruded into the flesh, at the SPCA Hospital.





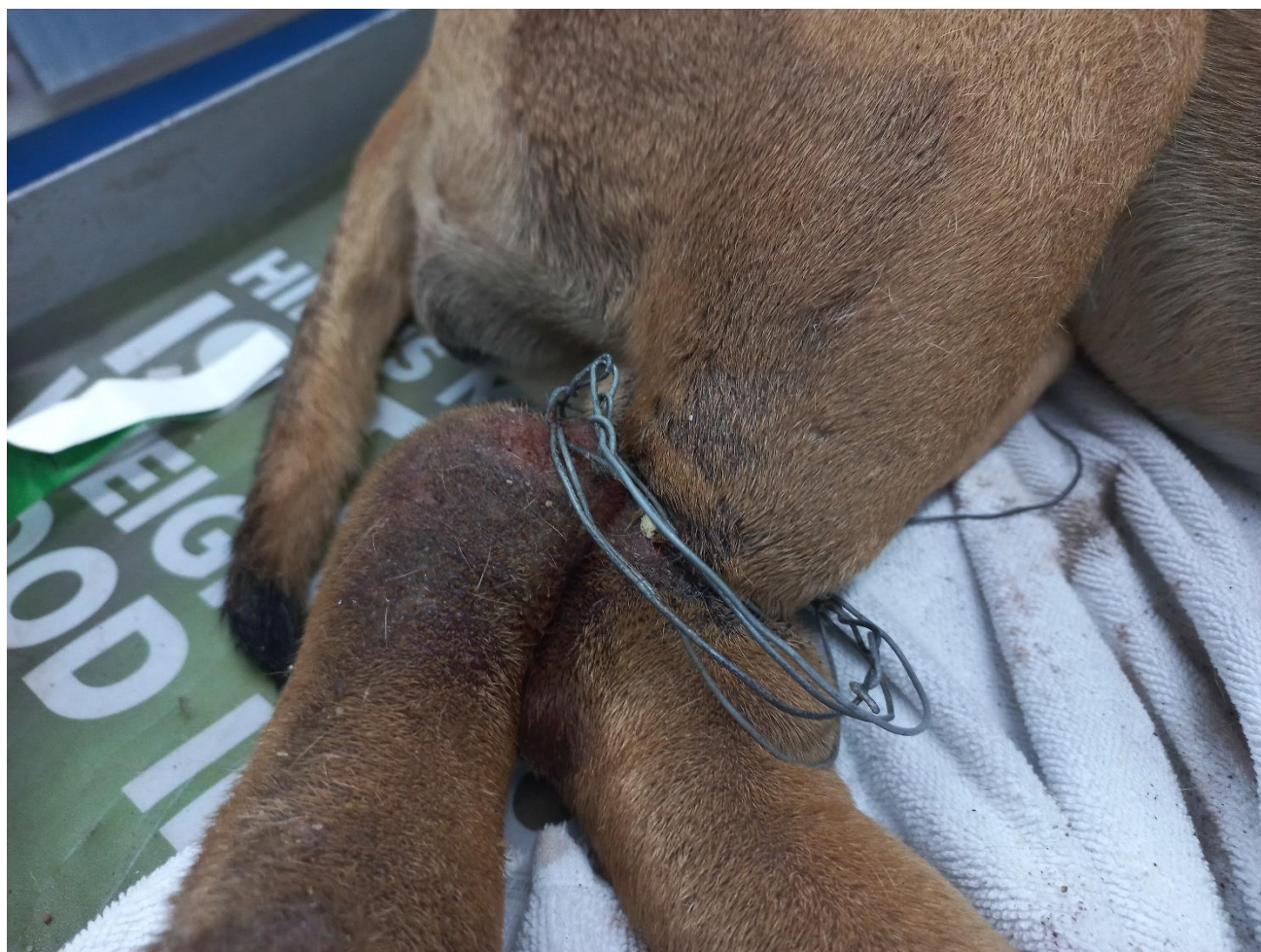

PHOTOGRAPHIC EVIDENCE "A"

Address: 36 Giraffe Street, Eastridge, Mitchells Plain, Cape Town

Owner: Ayabonga Mashexa

Date photos taken: 06 January 2022

Photos taken by: Insp. Carina Bodenstein

Photos taken with: Samsung Galaxy A32 Cell Phone

Picture 7: "20220106_165610"

Front view of the wire being cut loose after the dog has been sedated, at the SPCA Hospital.





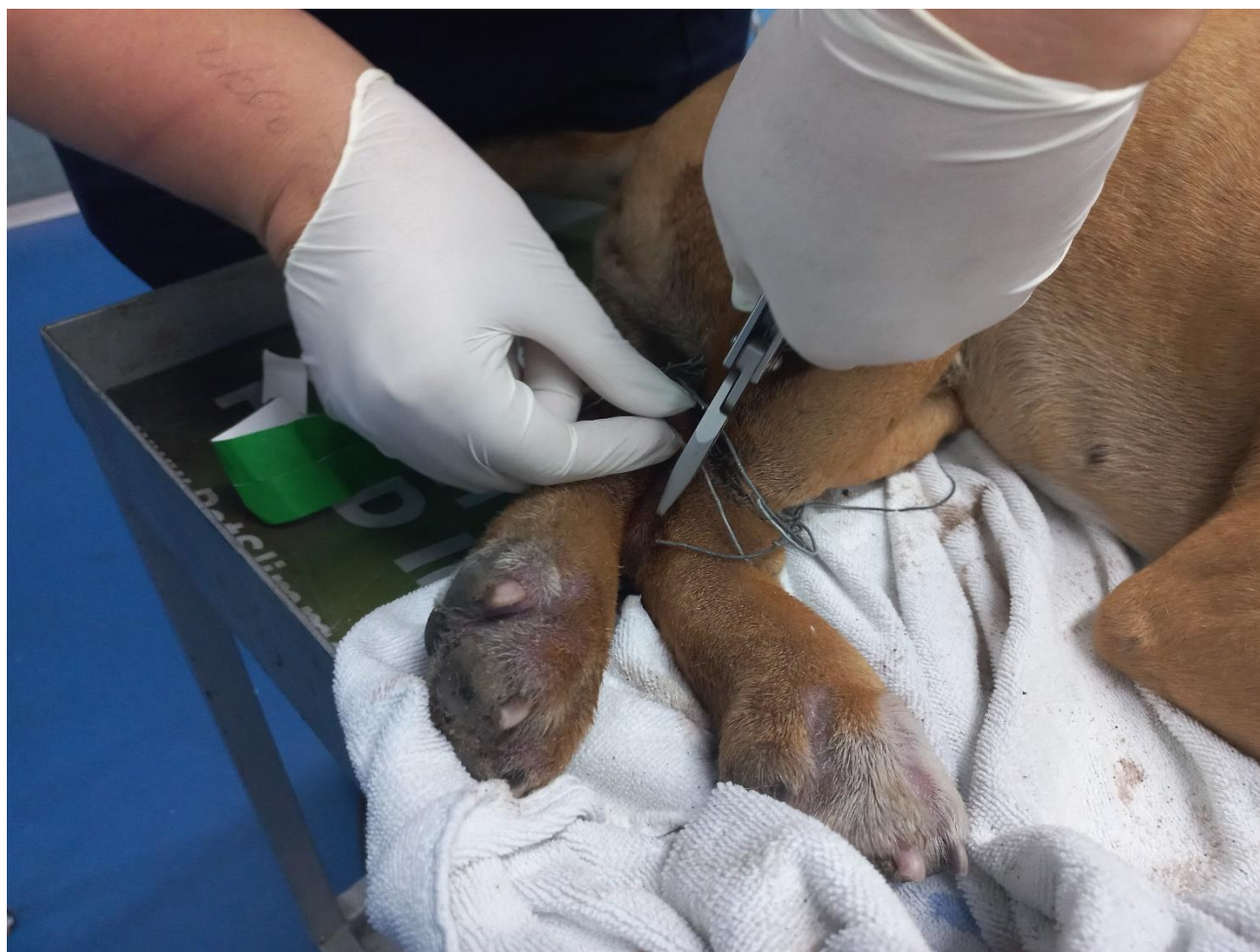

PHOTOGRAPHIC EVIDENCE "A"

Address: 36 Giraffe Street, Eastridge, Mitchells Plain, Cape Town

Owner: Ayabonga Mashexa

Date photos taken: 06 January 2022

Photos taken by: Insp. Carina Bodenstein

Photos taken with: Samsung Galaxy A32 Cell Phone

Picture 8: "20220106_170331"

The wire that was wrapped around the dog's legs 9-times. Pieces of flesh are visible on the wire due to the wire-skin penetration. The wire was placed next to a bolt-cutter for size comparison, at the SPCA Hospital.





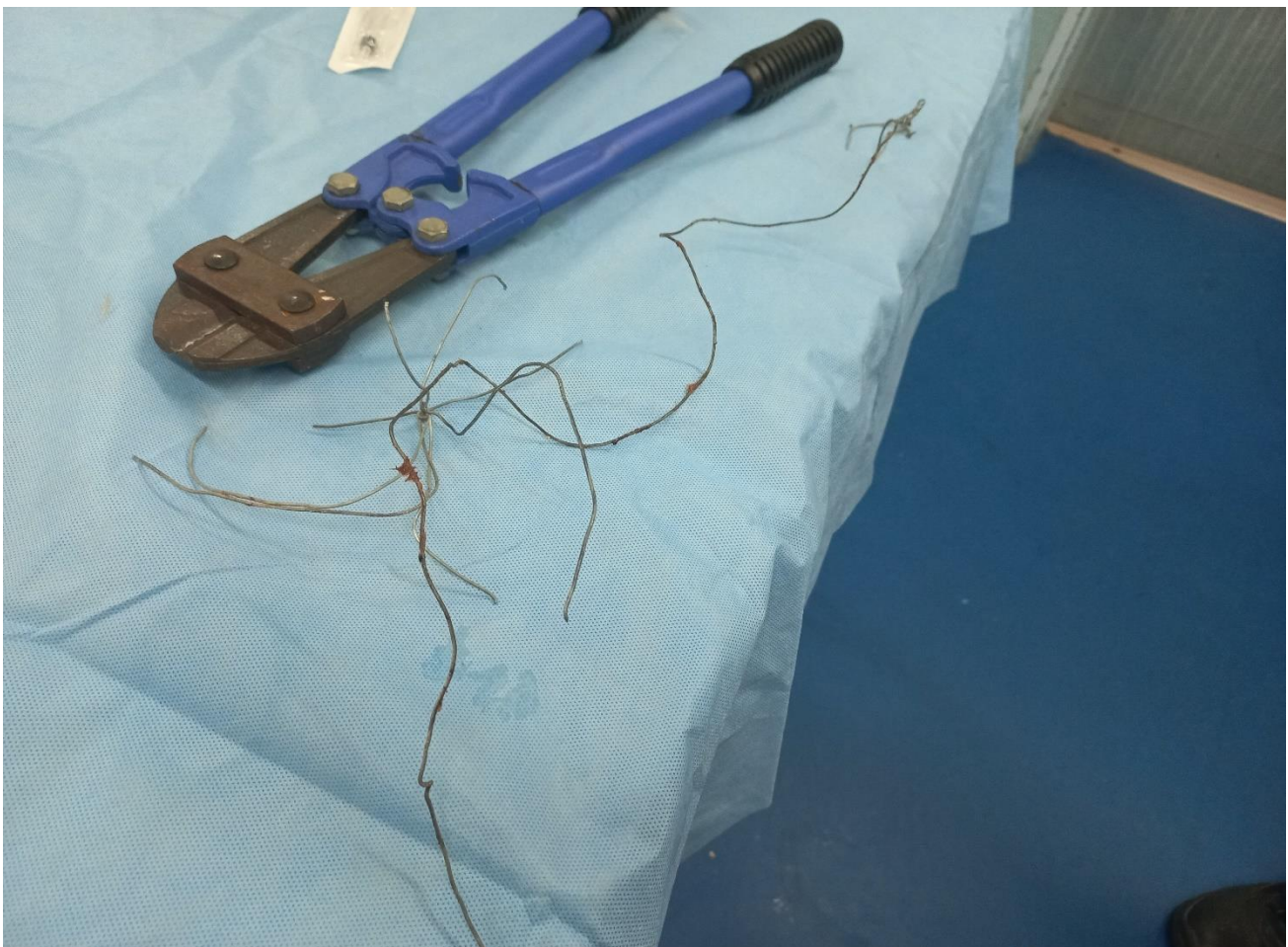



PHOTOGRAPHIC EVIDENCE "A"

Address: 36 Giraffe Street, Eastridge, Mitchells Plain, Cape Town

Owner: Ayabonga Mashexa

Date photos taken: 06 January 2022

Photos taken by: Insp. Carina Bodenstein

Photos taken with: Samsung Galaxy A32 Cell Phone, with flash.

Picture 9: "20220106_171038"

Full body right side view of the dog at the SPCA Hospital.





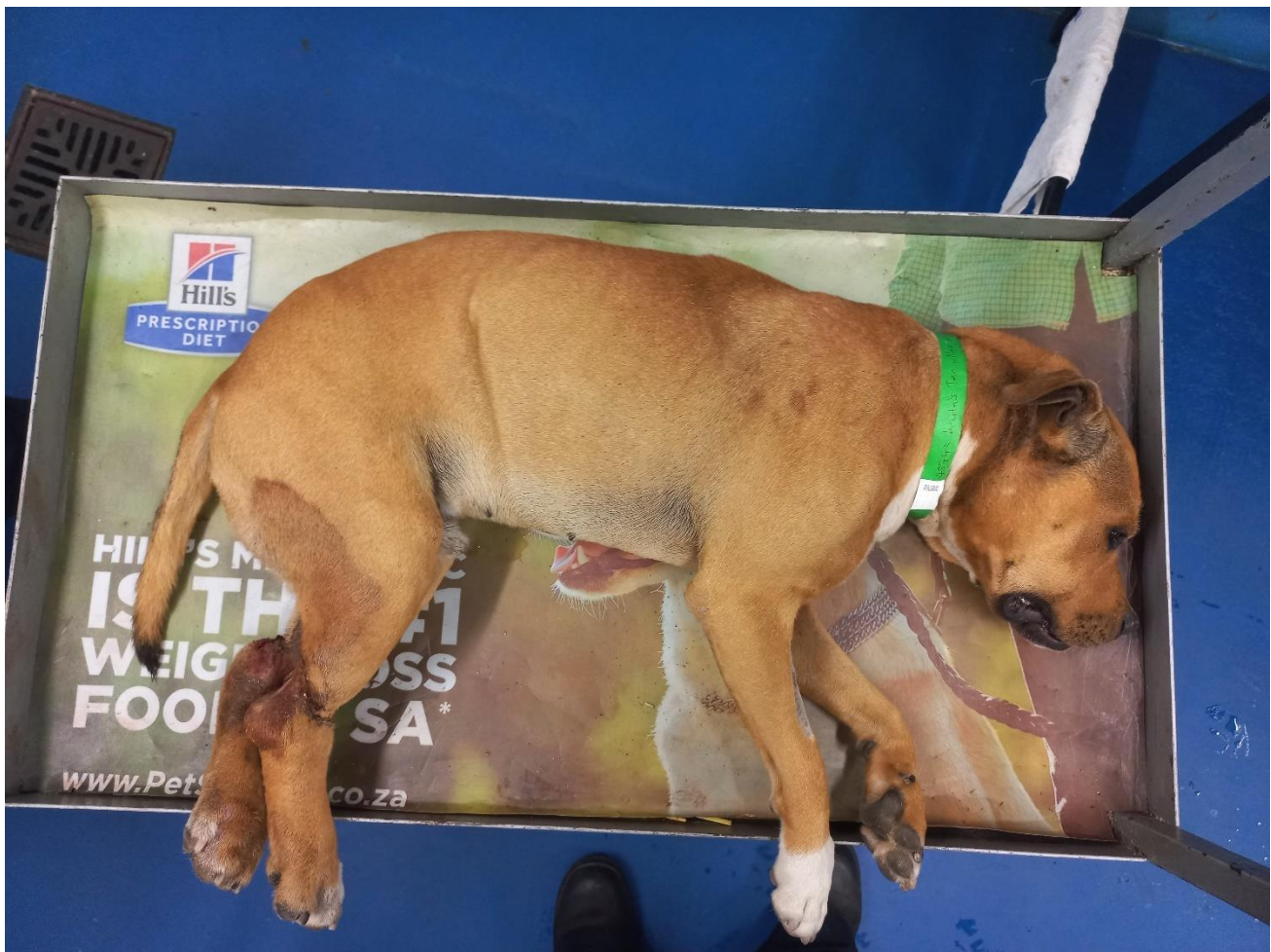



PHOTOGRAPHIC EVIDENCE "A"

Address: 36 Giraffe Street, Eastridge, Mitchells Plain, Cape Town

Owner: Ayabonga Mashexa

Date photos taken: 06 January 2022

Photos taken by: Insp. Carina Bodenstein

Photos taken with: Samsung Galaxy A32 Cell Phone, with flash.

Picture 9.1: "20220106_171058"

Close-up view of *Picture 9* of the dog's hind legs after the wire has been removed. Visible scarring on both legs is evident, at the SPCA Hospital.





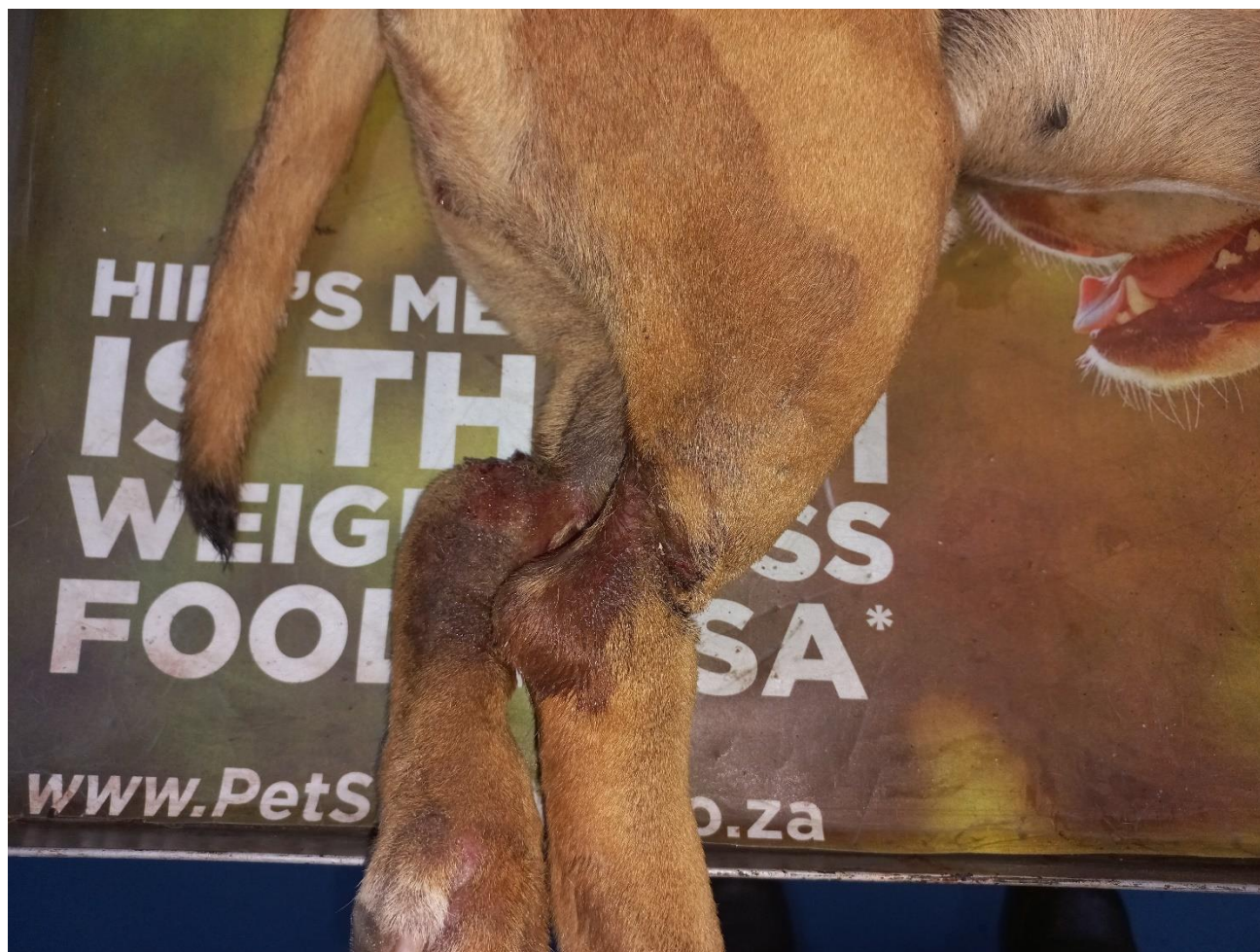

PHOTOGRAPHIC EVIDENCE "A"

Address: 36 Giraffe Street, Eastridge, Mitchells Plain, Cape Town

Owner: Ayabonga Mashexa

Date photos taken: 06 January 2022

Photos taken by: Insp. Carina Bodenstein

Photos taken with: Samsung Galaxy A32 Cell Phone, with flash.

Picture 9.2: "20220106_171111"

Close-up view of *Picture 9.1* of the dog's hind legs after the wire has been removed. Visible scarring on both legs is evident, at the SPCA Hospital.





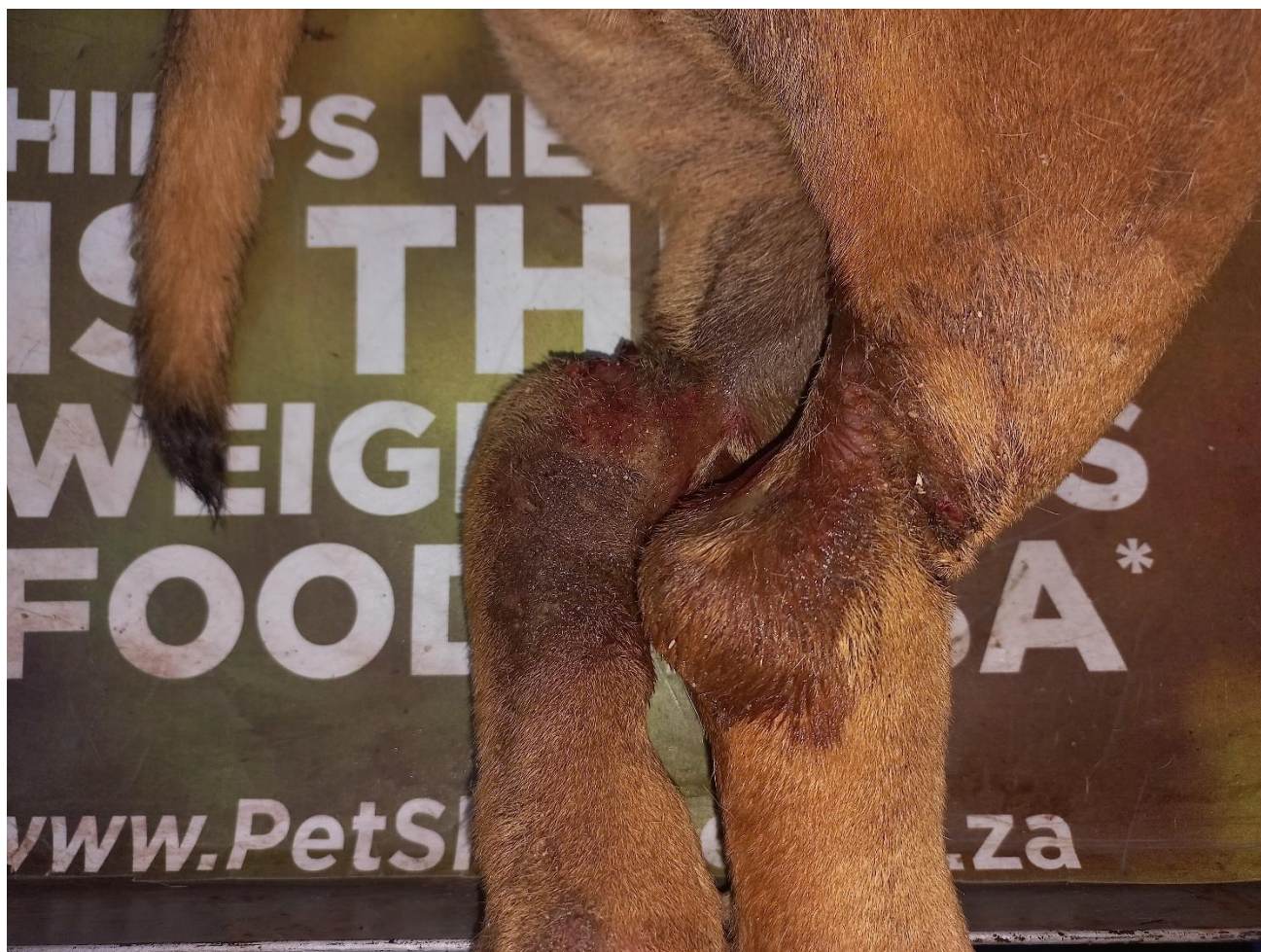



PHOTOGRAPHIC EVIDENCE "A"

Address: 36 Giraffe Street, Eastridge, Mitchells Plain, Cape Town

Owner: Ayabonga Mashexa

Date photos taken: 06 January 2022

Photos taken by: Insp. Carina Bodenstein

Photos taken with: Samsung Galaxy A32 Cell Phone

Picture 9.3: "20220106_170420"

Close-up view of *Picture 9* of the dog's hind legs after the wire has been removed. Visible scarring on both legs is evident, at the SPCA Hospital.





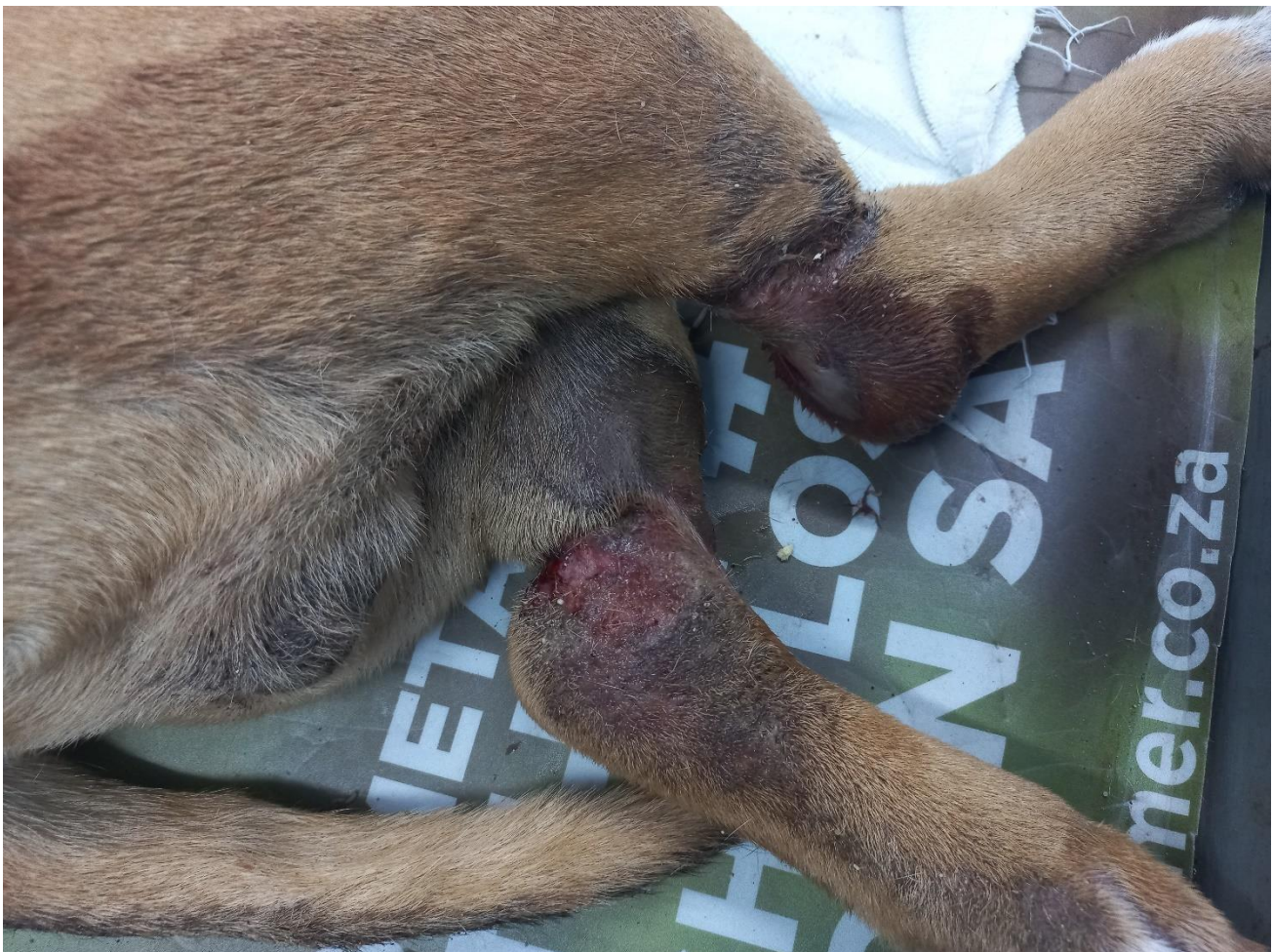



PHOTOGRAPHIC EVIDENCE "A"

Address: 36 Giraffe Street, Eastridge, Mitchells Plain, Cape Town

Owner: Ayabonga Mashexa

Date photos taken: 06 January 2022

Photos taken by: Insp. Carina Bodenstein

Photos taken with: Samsung Galaxy A32 Cell Phone

Picture 9.4: "20220106_170944"

Close-up view of the right hind leg after the wire has been removed. Multiple maggots were visible in the raw flesh, at the SPCA Hospital.





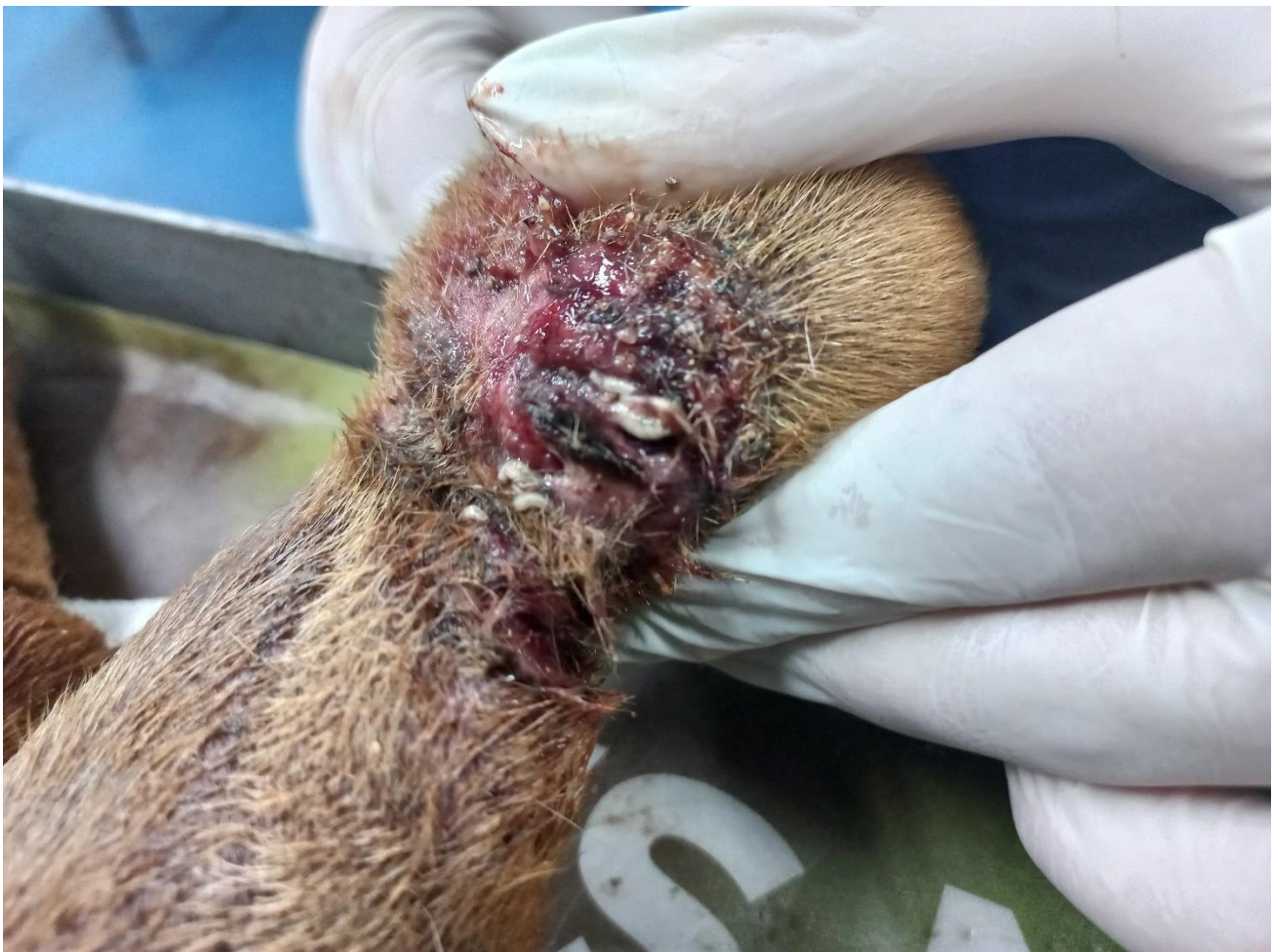



PHOTOGRAPHIC EVIDENCE "A"

Address: 36 Giraffe Street, Eastridge, Mitchells Plain, Cape Town

Owner: Ayabonga Mashexa

Date photos taken: 06 January 2022

Photos taken by: Insp. Carina Bodenstein

Photos taken with: Samsung Galaxy A32 Cell Phone

Picture 9.5: "20220106_170944"

Close-up view of the right hind leg after the wire has been removed. Severe swelling was observed as well as wire intrusion into the skin, at the SPCA Hospital.





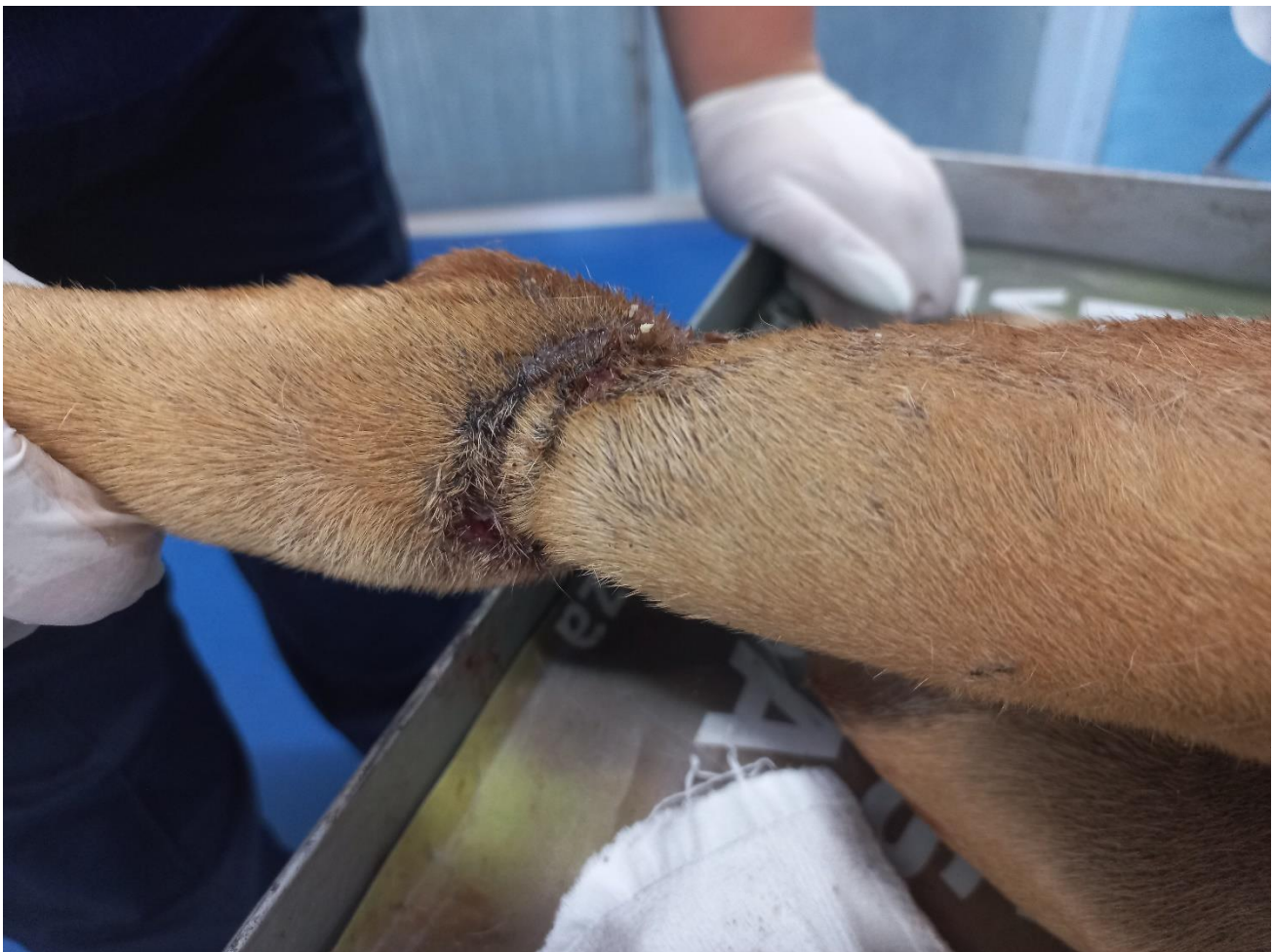



PHOTOGRAPHIC EVIDENCE "A"

Address: 36 Giraffe Street, Eastridge, Mitchells Plain, Cape Town

Owner: Ayabonga Mashexa

Date photos taken: 06 January 2022

Photos taken by: Insp. Carina Bodenstein

Photos taken with: Samsung Galaxy A32 Cell Phone, with flash.

Picture 10: "20220106_171139"

Full body left side view of the dog after the wire has been removed from both hind legs, at the SPCA Hospital.







PHOTOGRAPHIC EVIDENCE "A"

Address: 36 Giraffe Street, Eastridge, Mitchells Plain, Cape Town

Owner: Ayabonga Mashexa

Date photos taken: 06 January 2022

Photos taken by: Insp. Carina Bodenstein

Photos taken with: Samsung Galaxy A32 Cell Phone, with flash.

Picture 10.1: "20220106_171144"

Close-up view of *Picture 10* of the dog's hind legs after the wire has been removed, at the SPCA Hospital.







PHOTOGRAPHIC EVIDENCE "A"

Address: 36 Giraffe Street, Eastridge, Mitchells Plain, Cape Town

Owner: Ayabonga Mashexa

Date photos taken: 06 January 2022

Photos taken by: Insp. Carina Bodenstein

Photos taken with: Samsung Galaxy A32 Cell Phone, with flash.

Picture 10.2: "20220106_171151"

Close-up view of *Picture 10.1* of the dog's hind legs after the wire has been removed. Visible scarring was observed on both hind legs, as well as clear intrusions from the wire that has been wrapped around the legs, at the SPCA Hospital.





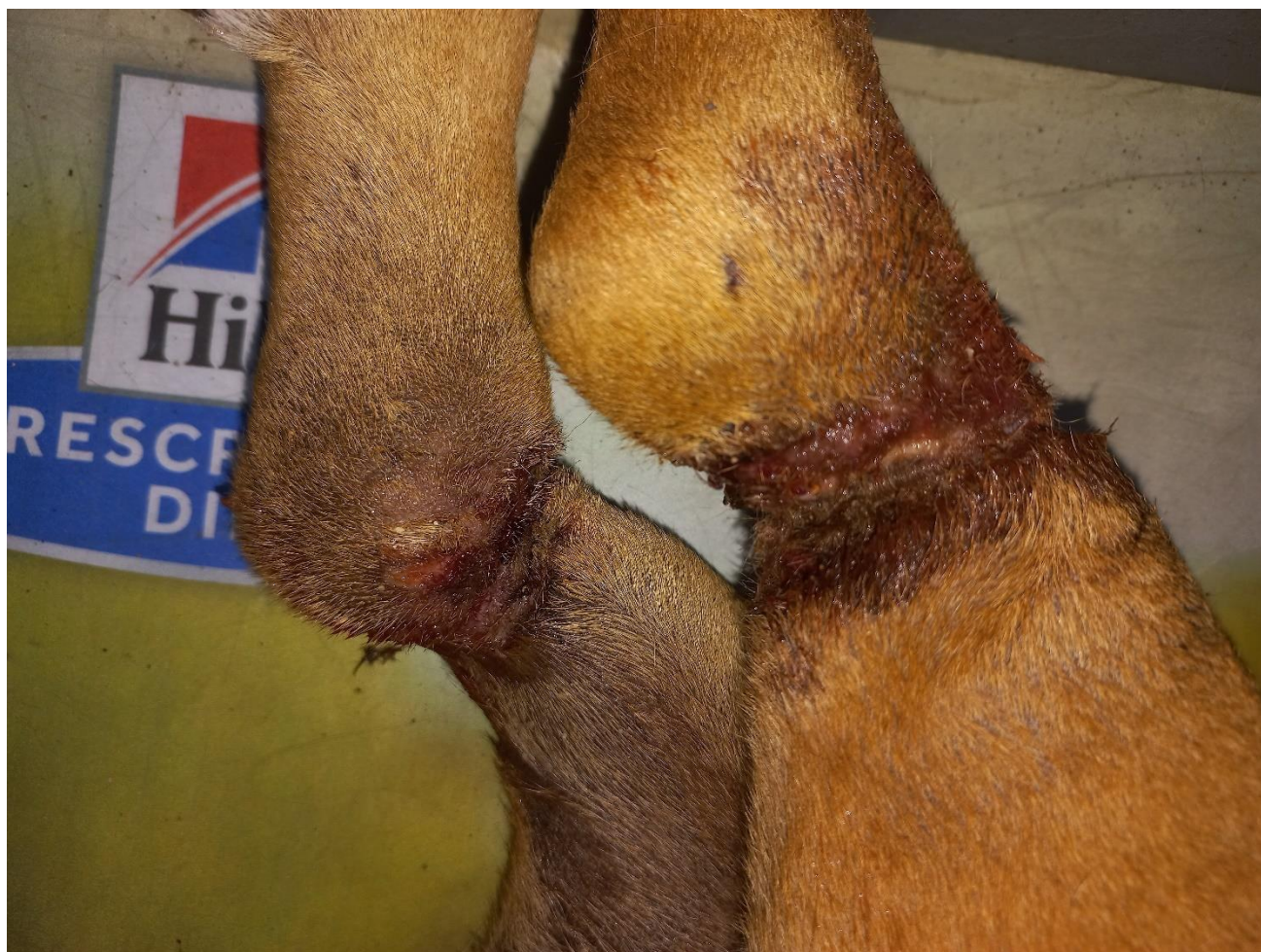



PHOTOGRAPHIC EVIDENCE "A"

Address: 36 Giraffe Street, Eastridge, Mitchells Plain, Cape Town

Owner: Ayabonga Mashexa

Date photos taken: 06 January 2022

Photos taken by: Insp. Carina Bodenstein

Photos taken with: Samsung Galaxy A32 Cell Phone, with flash.

Picture 11: "20220106_171205"

Close-up photo of both hind legs from behind after the wire has been removed from both hind legs. Visible scarring was observed on both hind legs, as well as clear intrusions from the wire that has been wrapped around the legs, at the SPCA Hospital.





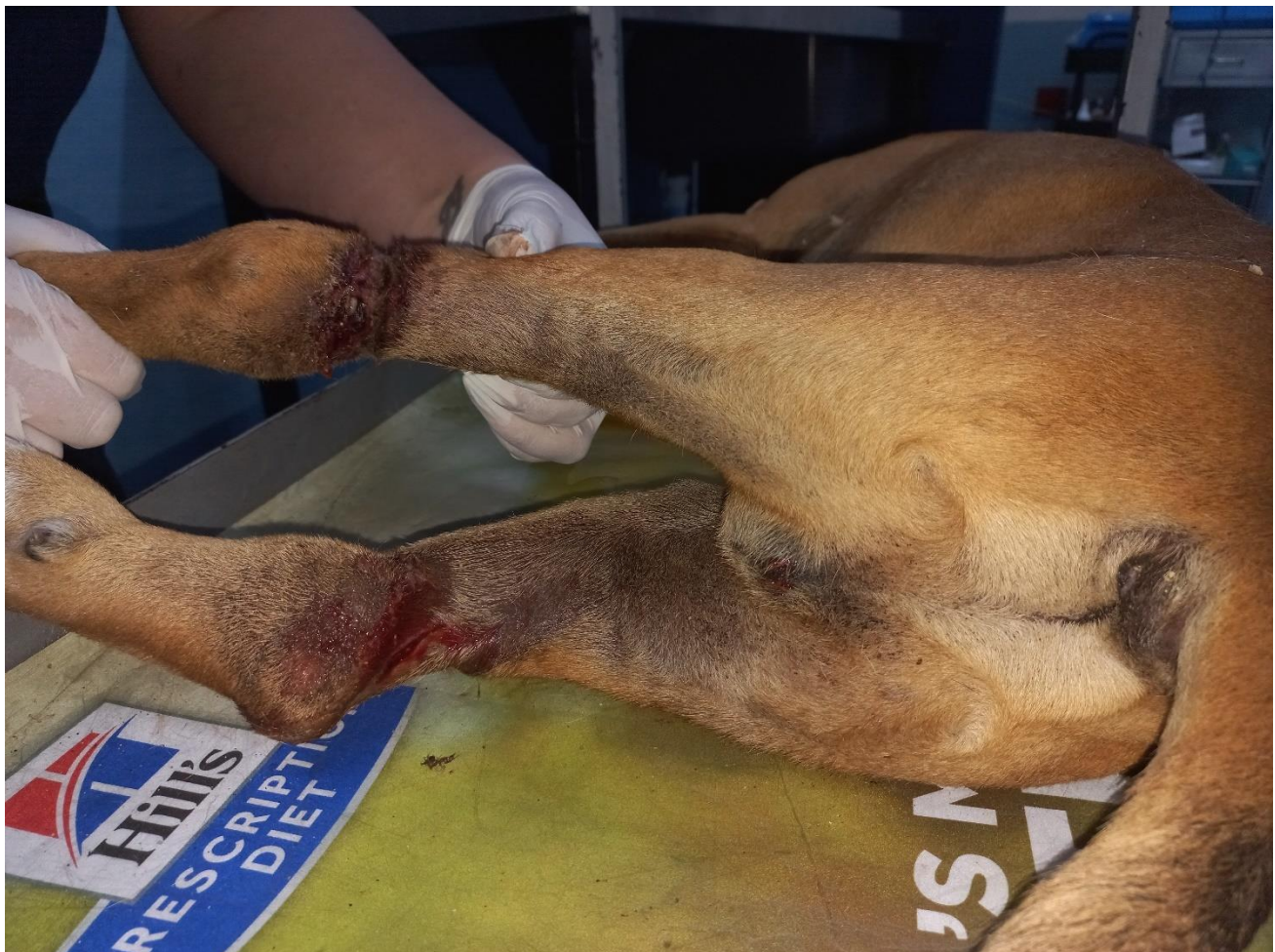



PHOTOGRAPHIC EVIDENCE "A"

Address: 36 Giraffe Street, Eastridge, Mitchells Plain, Cape Town

Owner: Ayabonga Mashexa

Date photos taken: 06 January 2022

Photos taken by: Insp. Carina Bodenstein

Photos taken with: Samsung Galaxy A32 Cell Phone, with flash.

Picture 11.1: "20220106_171224"

Close-up view of *Picture 11* of the dog's hind legs after the wire has been removed. A deep laceration is clearly visible on the right hind leg above the hock where the wire was wrapped around, at the SPCA Hospital.

