

Photographic Evidence B

Date taken: 16 March 2024

Address: Cape of Good Hope SPCA, Grassy Park

Taken by: Inspector Nicole Venter

Taken with: iPhone 8 Cellular Phone camera



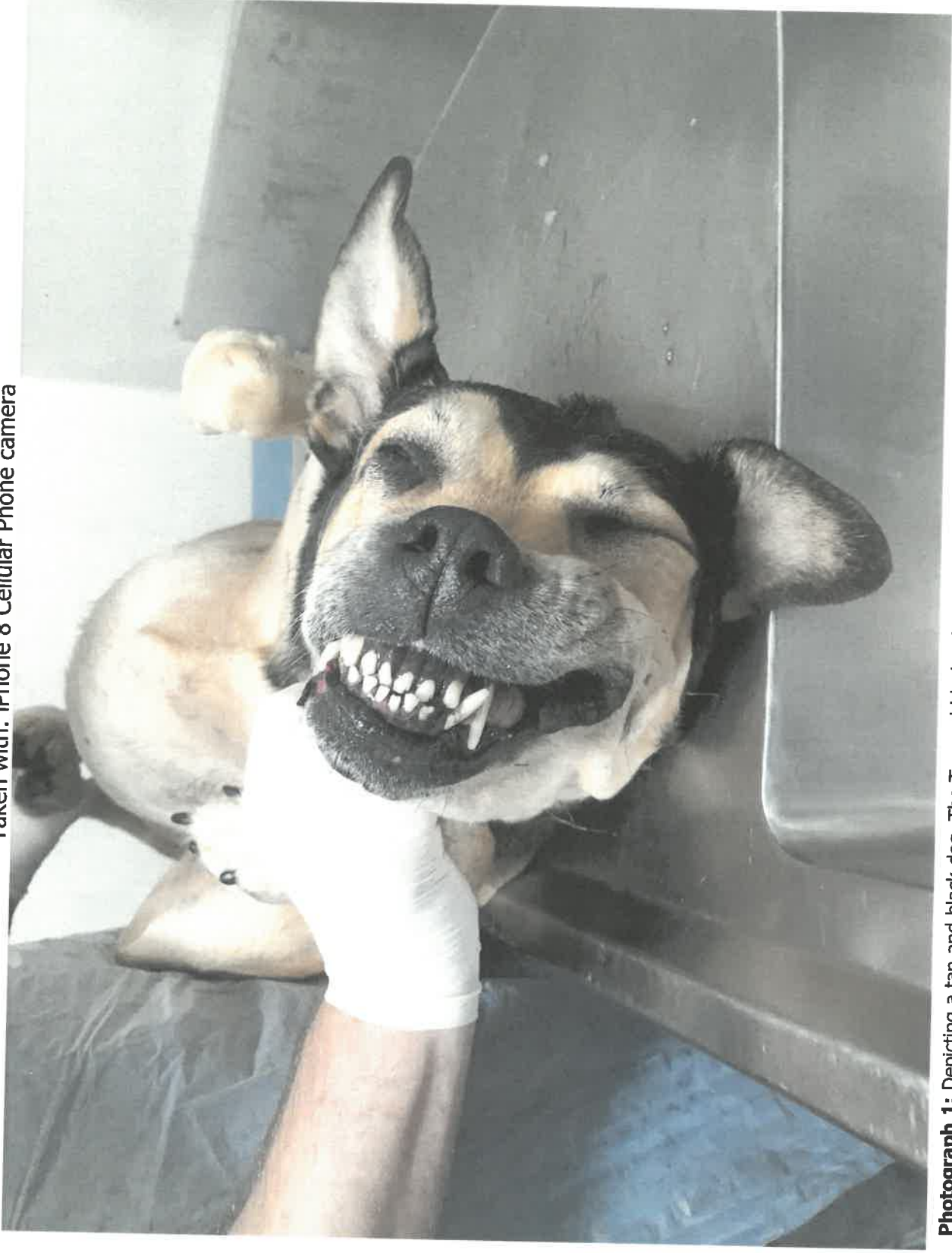

Photograph 1: Depicting a tan and black dog. The Tan and black colouration on the face is the same as the colouration on the face of the dog seen in video "WhatsApp Video 2024-03-25 at 13.32.11_a60123ee".



Photographic Evidence B

Date taken: 16 March 2024

Address: Cape of Good Hope SPCA, Grassy Park

Taken by: Inspector Nicole Venter

Taken with: iPhone 8 Cellular Phone camera



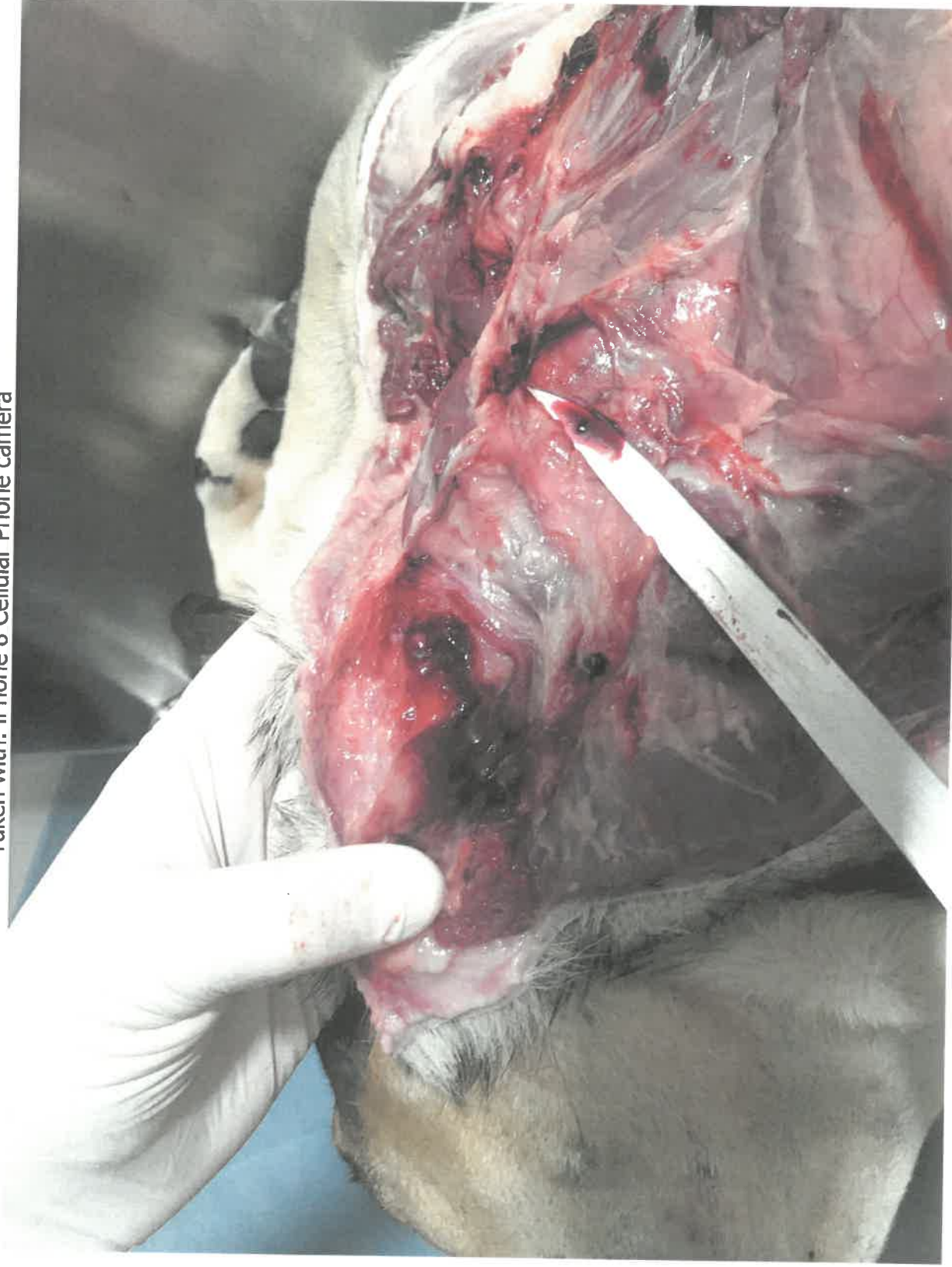

Photograph 2: Depicting subcutaneous bruising around the cranial of the neck of the dog seen in Photograph 1. The bruising around the neck of the dog is consistent with the tethers used on the dog as seen in video "WhatsApp Video 2024-03-25 at 13.32.11_a60123ee".



Photographic Evidence B

Date taken: 16 March 2024

Address: Cape of Good Hope SPCA, Grassy Park

Taken by: Inspector Nicole Venter

Taken with: iPhone 8 Cellular Phone camera



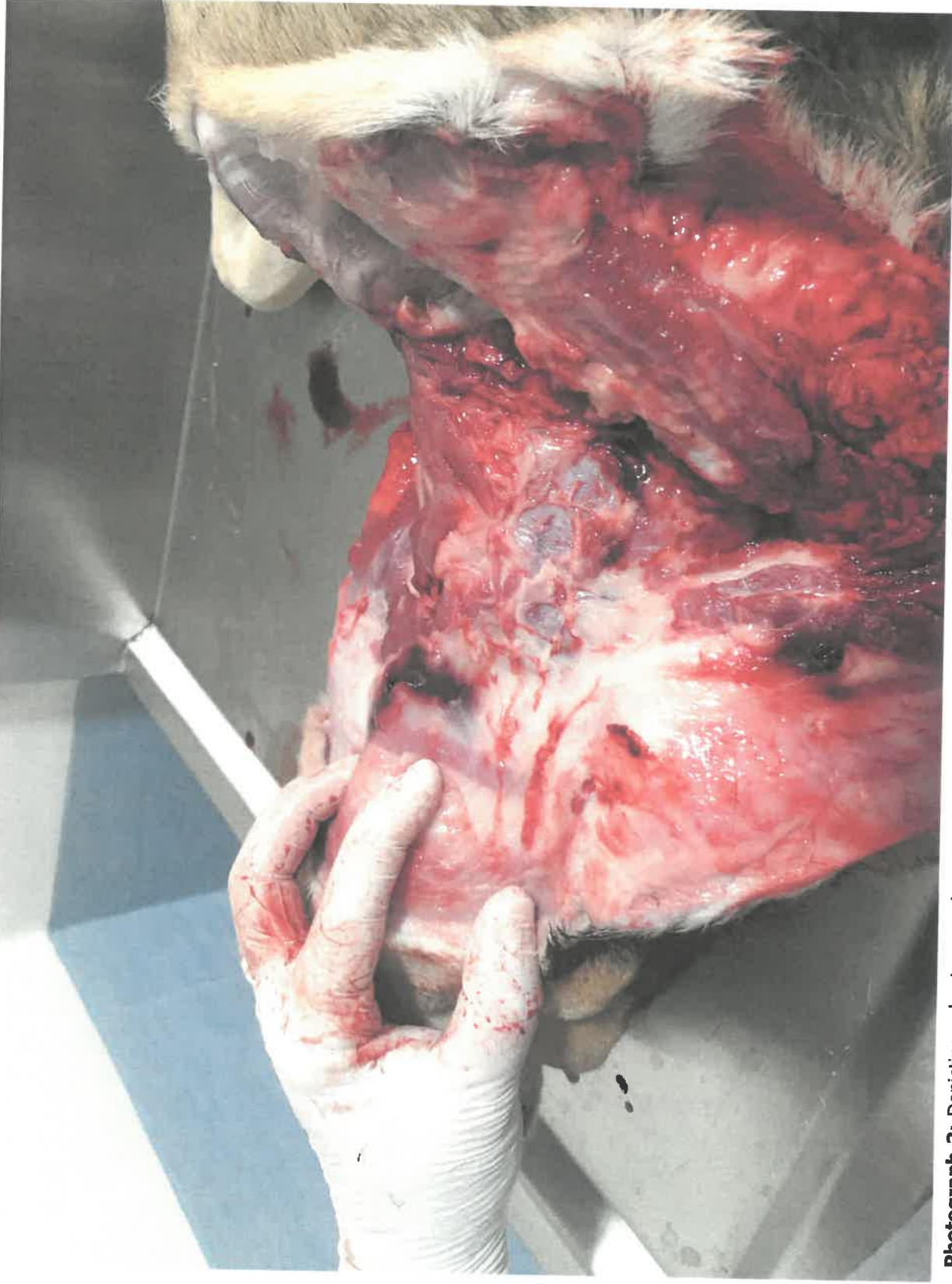

Photograph 3: Depicting subcutaneous bruising around the cranial of the neck of the dog seen in Photograph 1. The bruising around the neck of the dog is consistent with the tethers used on the dog as seen in video "WhatsApp Video 2024-03-25 at 13.32.11_a60123ee".



Photographic Evidence B

Date taken: 16 March 2024

Address: Cape of Good Hope SPCA, Grassy Park

Taken by: Inspector Nicole Venter

Taken with: iPhone 8 Cellular Phone camera



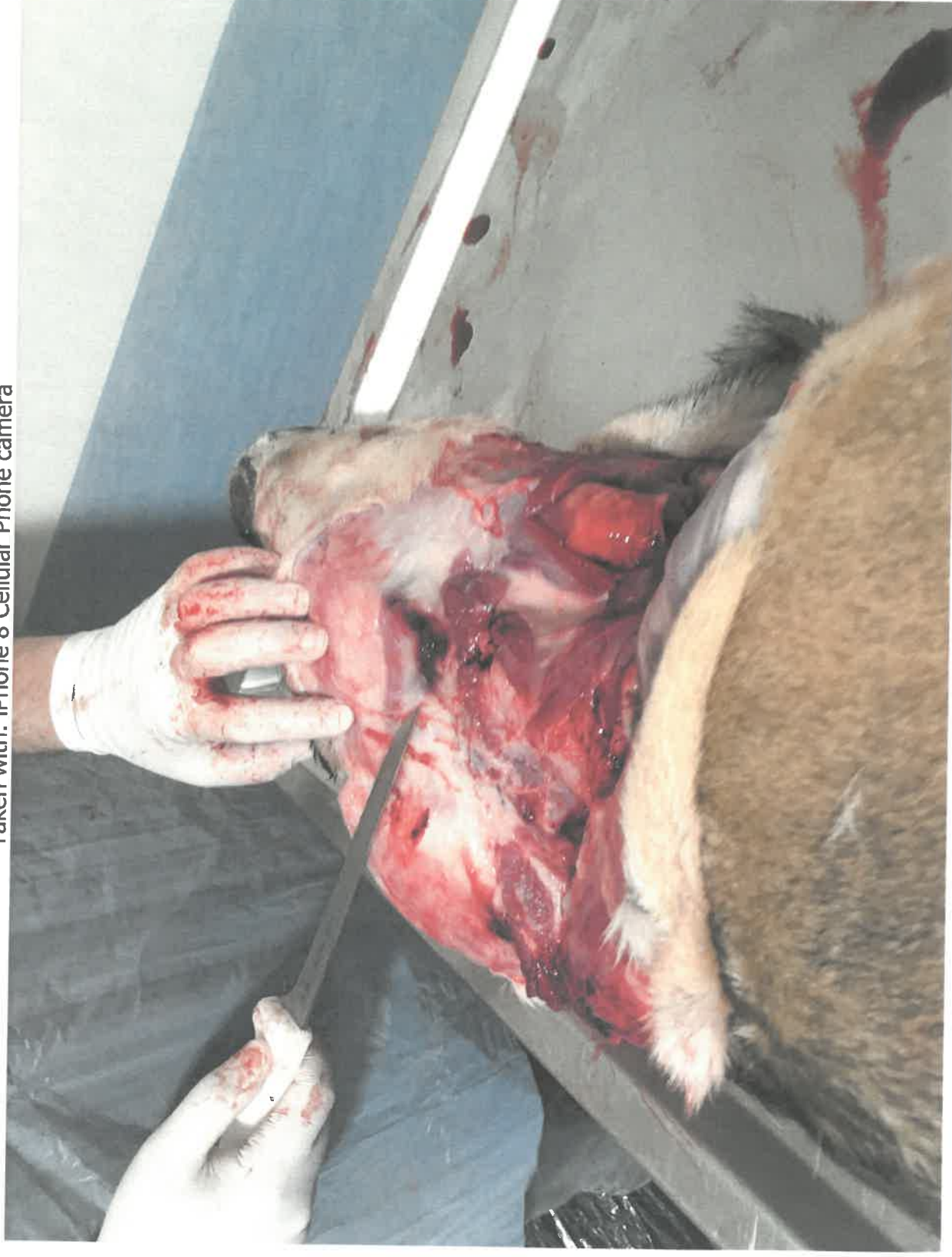

Photograph 4: Depicting subcutaneous bruising around the cranial of the neck of the dog seen in Photograph 1. The bruising around the neck of the dog is consistent with the tethers used on the dog as seen in video "WhatsApp Video 2024-03-25 at 13.32.11_a60123ee".