



Groenkloof

Dierekliniek | Est. 2015

Proudly working with **companion**

8 Faure Street
MALMESBURY
022 487 1157

42 Main Street
RIEBEEK-KASTEEL
082 089 1234

PO Box 298, Malmesbury, 7299

E-mail: admin@groenkloofdierekliniek.co.za

Website: www.groenkloofdierekliniek.co.za

EMERGENCY NO.: 081 855 0301

01 August 2024

To whom it may concern

Veterinary Health Report

Examined on 31 July 2024.

Patient: KAIZER, GERMAN SHEPHERD DOG

MALE, INTACT

MICROCHIP NR: 933071000037389

AGE: Senior +- 9 years old

Owner: Dogs and All

History: Kaizer is a working dog

CLINICAL ASSESSMENT:

Older dog. BCS 2/9 moderate dental disease. Weak on back legs. Heath parameters all within normal limits.

ORTHOPEDIC EXAMINATION:

Left and right front legs overextension of carpus and reduced range of motion on both elbows.

Spine palpation collapse from lumber palpation and ventral flexion from lumbosacral area.

Severely reduced range of motion on hips in all directions. Painful on both hips.

DIAGNOSIS:

Severe hip arthritis.

RECOMMENDATION:

Kaizer is no longer medically fit for duty and should be retired from active duty immediatly

Yours Sincerely


DR E KOTZÈ


01 August 2024

Groenkloof Dierekliniek
Tel: 022 487 1157
Faurestr. 8, Malmesbury, 7300



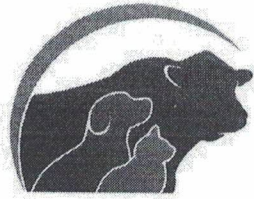

Groenkloof

Dierekliniek | Est. 2015

Proudly working with **co.mpanion**

8 Faure Street
MALMESBURY
022 487 1157

42 Main Street
RIEBEEK-KASTEEL
082 089 1234

PO Box 298, Malmesbury, 7299

E-mail: admin@groenkloofdierkliniek.co.za

Website: www.groenkloofdierkliniek.co.za

EMERGENCY NO.: 081 855 0301

01 August 2024

To whom it may concern

Veterinary Health Report

Examined on 31 July 2024.

Patient: SHIBA, GERMAN SHEPHERD DOG

FEMALE, SPAYED

MICROCHIP NR: 933071000256579

AGE: Senior +- 8years old

Owner: Dogs and All

History: Shiba is a working dog

CLINICAL ASSESSMENT:

Lameness 1/5 on the left hind leg. Health parameters all within normal limits, - older dog.

ORTHOPEDIC EXAMINATION:

Left front leg reduced range of motion on the shoulder and elbow, painful on palpation of the left elbow as well.

Right front leg reduced range of motion on the elbow flexing and extending.

Right and left hind legs reduced range of motion on hips. Painful on left hind hip extending and abduction.

DIAGNOSIS:

Severe left hind hip arthritis and moderate bilateral elbow arthritis.

RECOMMENDATION:

Shiba is no longer medically fit for duty and should be retired from duty immediately

Yours Sincerely


DR E KOTZE


01 August 2024

Groenkloof Dierekliniek

Tel: 022 487 1157

Faurestr. 8, Malmesbury, 7300